

Journal of Advances in Medicine and Medical Research

34(22): 166-170, 2022; Article no. JAMMR. 91422

ISSN: 2456-8899

(Past name: British Journal of Medicine and Medical Research, Past ISSN: 2231-0614,

NLM ID: 101570965)

Atypical Clinical Presentation of Childhood Osteosarcoma: Case Report

Eneh Chizoma Ihuarula a*# and Nduka Ugochukwu Franklin b†

^a Department of Paediatrics, Enugu State University of Science and Technology, Enugu State University Teaching Hospital (ESUT-TH) Parklane, P.M.B. 1030, Enugu State, Nigeria. ^b Enugu State University Teaching Hospital (ESUT-TH) Parklane, P.M.B. 1030, Enugu State, Nigeria.

Authors' contributions

This work was carried out in collaboration between both authors. Author NUF wrote the initial draft of the manuscript, did the literature searches and took the photographs. Author ECI designed the study, reviewed the draft and wrote the final manuscript with the references. Both authors read and approved the final manuscript.

Article Information

DOI: 10.9734/JAMMR/2022/v34i2231589

Open Peer Review History:

This journal follows the Advanced Open Peer Review policy. Identity of the Reviewers, Editor(s) and additional Reviewers, peer review comments, different versions of the manuscript, comments of the editors, etc are available here:

https://www.sdiarticle5.com/review-history/91422

Received 8 July 2022 Accepted 15 September 2022 Published 21 September 2022

Case Study

ABSTRACT

Aim: Highlight childhood Osteosarcoma as uncommon in a pre-adolescent female's scapula. Presentation of Case: 9-year-old female with left scapular outgrowth, weight loss, paleness cachexia and axillary lymphadenopathy. Mass measured 27 by 53 cm, hard, tender with smooth, shiny unattached skin. Shoulder and Chest CT showed huge, well demarcated, heterogenous 14.6cm by 13.4cm by 14.4cm soft tissue mass with lobulated margins on the left scapular with its lytic destruction. Multiple nodules were seen on ipsi-lateral lung involving adjacent pleura. Malignant mesenchymal moderately pleomorphic cells with large pleomorphic hyperchromatic occasionally mitotic nuclei in a fibrous background with neoplastic lacy bone trabeculae, alternating hyper-cellular and hypo-cellular areas, dilated congested vessels were visualized on histology. Metastatic Osteosarcoma was diagnosed. Neo-adjuvant chemotherapy was given. Surgical tumor debulking awaited.

Discussion: The peak age for childhood Osteosarcoma is reported as 10–14 years for females and 15–19 years in males which coincides with the adolescent growth spurt in both sexes (Tanner stage 3 or Sexual Maturation Rating (SMR) 3 in girls). Our pre-adolescent patient is noteworthy

^{*} Senior Lecturer and Consultant Paediatrician,

[†] Senior Registrar,

^{*}Corresponding author: E-mail: enehchizoma5c@gmail.com;

hence our documentation. In children Osteosarcoma occur primarily in the metaphyseal region of tubular long bones with 42% in the femur, 19% tibia and 10% humerus. Rarely in skull, pelvis or scapular (8%). The inflammatory features seen in osteosarcoma mimic osteomyelitis, cellulitis, trauma and benign bone tumors as strong differentials. Our patient's late presentation features rather mimic our diagnosis. Our patient's histology support Osteoblastic Osteosarcoma with high grade histology. A variant previously reported in sacrum, iliac crest and pubis. Late presentation seen has been cited as a major factor affecting surgical method as it will in this case. Otherwise limb salvage surgery with chemotherapy remains the management with best outcome.

Conclusion: Scapular Osteosarcoma in a pre-adolescent female is an uncommon presentation, hence this report.

Keywords: Osteosarcoma; scapula; pre-adolescent; female; atypical.

1. INTRODUCTION

Osteosarcoma is the most common primary tumor in children malignant bone adolescents globally [1] accounting for 21.6% of bone tumors in children aged 0-14 years in Enugu Nigeria [2]. It accounts for about 3% of pediatric cancers globally and has a bimodal age distribution worldwide [3]. The first peak incidence occurs during the second decade of life at the adolescent growth spurt while the second peak is in older adults during the seventh and eighth decades of life [3,4]. Generally males and African-American children are more affected than females and Caucasians respectively [3]. However peak age and incidence rates coincide with pubertal changes in bone growth, hormones and development in both sexes. Thus a later age and higher rates in males (age 15-19, peak rate of 9-15 cases/million population) compared to (age 10-14, peak rate of 6-10 cases/million population) have been reported

The etiology of Osteosarcoma in most patients is predilection unknown however: the adolescent age of growth spurt and sites of maximum growth suggests a relationship with rapid bone proliferation [6]. Certain genetic predispose to development conditions osteosarcoma; hereditary Retinoblastoma, Li-Fraumeni syndrome, Rothmund Thompson syndrome [7]. Also exposure to alkylating agents and irradiation has been linked to development of the tumor [7].

Osteosarcoma is defined by the presence of malignant mesenchymal cells-producing osteoid or immature bone. Its origin is majorly in the metaphyseal region of tubular long bones, with 42% occurring in the femur, 19% in the tibia, and 10% in the humerus [8]. Other common locations are the skull and pelvis which occur in about 8% of osteosarcoma cases [8]. In adults the tumour usually involves the axial skeleton and flat bones

and occur as a result of malignant transformation from pre-existing conditions like Paget disease, irradiation, osteochondroma and other benign bone processes [9].

The common presenting features are pain, limping and swelling which can be easily dismissed as minor trauma due to the active nature of the age group. Plain X-ray, bone scans and magnetic resonance images are required for diagnosis however confirmation is by biopsy of the lesion.

Chemotherapy and ablative surgery of primary tumor are the main stay of treatment [7]. Prognosis depends on the type, presence of metastasis and location of primary tumor. Up to 75% of patients are cured in non metastatic extremity tumors [7].

We present this notable case of Osteosarcoma of the scapular in a pre-adolescent 9-year old female.

1.1 Aim

Create awareness that childhood Osteosarcoma may occur at such uncommon sites as the flat bone of the scapular, a site reported more in adult patients.

2. PRESENTATION OF CASE

A is a 9-year-old female who presented to the Children' Emergency Room of the Enugu State University Teaching Hospital, Parklane, Enugu, Enugu State, Nigeria, with a progressive, painful outgrowth over her left scapular noted three months prior to presentation, progressive weight loss that started two months prior to presentation and paleness of the body noted four days prior to presentation. The patient had visited a private hospital where excision biopsy was done before presentation. She had no prior exposure to

alkylating agents and irradiation, no family or personal history of associated genetic syndromes.

At presentation, she was cachetic, pale, with significant axillary lymphadenopathy. She had a huge oval mass covering the entire left scapular and extending to the shoulder and the axilla and measuring about 27 by 53 cm in its widest diameter. Mass was firm to hard and tender to touch with a smooth, shiny unattached skin surface and a transverse incision scar across its longest diameter. Patient weighed 24.5kg which falls between $10^{\rm th}$ and $25^{\rm th}$ centile on the CDC Respiratory system findings essentially normal. Presumptive diagnoses of Rhabdomyosarcoma and Neuroblastoma were made. She was admitted and stabilized with antibiotics, analgesics, hematinics, intravenous fluids and several courses of blood transfusion.

Laboratory tests (Complete blood count, serum Electrolytes/Urea/Creatinine, Liver function) and (posteroanterior Radiological investigations Chest radio-graph and shoulder CT scans) were done. Complete blood count showed elevated white cell count with neutrophil total predominance, elevated platelet count and moderate anaemia. Serum electrolyte urea and creatinine results were within normal range while Liver function test showed elevated total bilirubin and aspartate transaminase, the viral screenings (HIV. HBV and HCV) were negative. Shoulder and Chest CT showed relatively huge, well demarcated, heterogenous soft tissue mass with lobulated margins that measures 14.6cm by

Fig. 1a. External appearance of the osteosarcoma (back)

13.4cm by 14.4cm and is centered on the left scapular with its lytic destruction. Apparent involvement of adjacent pleura noted. Multiple ipsi-lateral, randomly distributed pulmonary nodules seen. An impression of advanced soft tissue sarcoma of the scapular region with lytic bone destruction and pulmonary metastasis (solitary fibrous tumor r/o osteosarcoma) was made.

2.1 Histopathology Report

Histopathology report showed sections of malignant mesenchymal proliferation consisting of moderately pleomorphic cells in a fibrous background with neoplastic lacy bone trabeculae. Also there were hyper cellular areas alternating with hypo cellular areas. Dilated congested vascular channels were present. Malignant cells with moderate atypia, large pleomorphic hyperchromatic nuclei and occasional mitosis were visualized.

On account of the above findings, a final diagnosis of metastatic Osteosarcoma was made. Following extensive counseling of the family and work up, Neo-adjuvant chemotherapy with Doxorubicin and Cisplatin was commenced. Patient received three 21-day cycles of Doxorubicin daily on days 1-3 and Cisplatin on day one. Chemotherapy was well tolerated. Tumor size reduction was noted following commencement of Neo-adjuvant chemotherapy as diameter reduced to 29cm by 34cm. She is currently awaiting surgical tumor debulking and recommencement of chemotherapy.

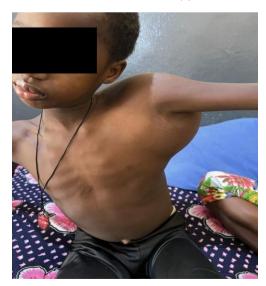

Fig. 1b. External appearance of the osteosarcoma (front)

Fig. 1. Morphology of disease

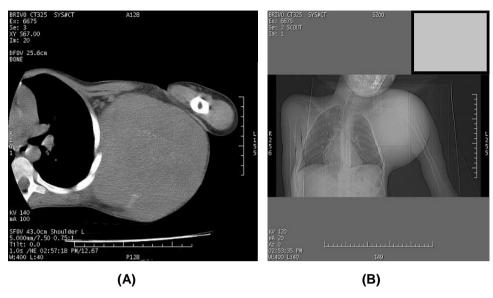

Fig. 2. Morphology of the osteosarcoma, (CT-Scan)

3. DISCUSSION

The peak age for childhood Osteosarcoma is reported as 10–14 years for females and 15–19 years in males [5]. Our patient's slightly earlier age of presentation is thus noteworthy hence this documentation. This peak age coincides with the adolescent growth spurt in both sexes. The adolescent growth spurt occurs in consonant with Tanner stage 3 or Sexual Maturation Rating (SMR) 3 in girls, a stage characterized by breast and areola enlargement as well as darker, curly pubic hair [10]. However our pre-adolescent index patient's SMR is not in consonant with the reported normal variants, thus our interest.

We report this unlikely presentation of childhood Osteosarcoma in the scapular which is at variance with sites reported in children such as 42% in the metaphyses of the femur, 19% in the tibia, and 10% in the humerus [8]. Other common locations are the skull and pelvis which occur in about 8% of osteosarcoma cases [8]. Generally scapular tumors are rare in childhood [11,12] although Osteochondroma, Osteoid Osteoma, Chondrosarcoma, Osteosarcoma. sarcoma [4] may develop. The inflammatory features; pain and tenderness in the affected limb or bone, swelling and a noticeable mass in the arm, leg or area [7], restriction of movement and differential warmth seen in osteosarcoma as in the index case mimic osteomyelitis, cellulitis, trauma and benign bone tumors as strong differentials [13,14]. These therefore would have been our presumptive diagnoses but for the patient's late presentation thus its features rather mimic our preferred presumptive diagnoses.

Our patient's histology with mitosis, background bony trabeculae and pleomorphic cells support Osteoblastic Osteosarcoma with high grade [15] over the chondroblastic. telangiectatic and fibroblastic subtypes of conventional osteosarcoma [4]. This variant has equally been reported in uncommon areas of the axial skeleton such as sacrum, iliac crest and pubis [15]. The classic radio-graphic appearance described as sun burst pattern clearly suggests the aggressive bone-forming nature of the lesion [11]. Thus his to-pathological and radio-logical evidences are both diagnostic and supportive in our index patient.

The late presentation seen in our patient, common in resource- scarce settings like ours has been cited as a major factor underlying the choice of management, necessitating radical surgical procedures such as 'above knee' amputation in some instances [16]. Our patient who has had the benefit of chemotherapy will and get surgery post chemotherapy since limb salvage surgery or amputation in addition to chemotherapy is the reported management with best outcome [7]. Hopefully this will extend her mean survival time despite the poor prognostic index which her late presentation pose.

4. CONCLUSION

Osteosarcoma in a pre-adolescent female as well as its affectation of the scapular are uncommon presentations of this relatively rare childhood tumour, so should be reported.

CONSENT

Written consent was obtained from the Institution's Ethics Review Board and the patient's mother before this report.

ETHICAL APPROVAL

This was obtained from the hospital's Ethics Committee.

ACKNOWLEDGEMENT

The authors wish to acknowledge the nurses in Pediatric ward of the hospital for their diligence in the care of this patient.

COMPETING INTERESTS

Authors have declared that no competing interests exist.

REFERENCES

- Taran SJ, Taran R, Malipatil NB. Pediatric osteosarcoma: An updated review. Indian J Med Paediatr Oncol. 2017;38:33-43.
- 2. Chukwu COO, Okidi OO. Childhood bone tumours seen at the National Orthopaedic Hospital Enugu. Jnl of Medical Investigation and Practice. 2000;1:49-51.
- Ottaviani G, Jaffe N. The epidemiology of osteosarcoma. Cancer Treat Res. 2009; 152:3-13.
 DOI: 10.1007/978-1-4419-0284-9_1. PMID: 20213383.
- Cripe TP, Roberts RD. Pediatric osteosarcoma. Medscape>Drugs & Diseases> Pediatric General Medicine; 2021. January 5.
- Mirabello L, Troisi RJ, Savage SA. Osteosarcoma incidence and survival rates from 1973 to 2004: data from the Surveillance, Epidemiology, and End Results Program". Cancer. 2009;7(115): 1531–43.

- 6. Menendez N, Epelman M, Shao L, Douglas D, Meyers AB. Pediatric osteosarcoma: Pearls and pitfalls. Elsevier. February 2022;43(1):97-114.
- 7. Arndt CAS. (Ed.). Neoplasms of bone. Nelson Paediatrics (20th ed.). Philadelphia: Elsevier. 2016;Chapter 501:2471.
- 8. Eaton BR, Schwartz R, Vatner R, Yeh B, Claude L, Indelicaro DJ, et al. Osteosarcoma. Pediatr Blood Cancer. 2021; 68 (Supp. 2):e28352. DOI:https://doi.org/10.1002/pbc.28352
- 9. Katchy KC, Ziad F, Alexander S, Gad H, Abdel Mota'al M. Malignant bone tumors in Kuwait: A 10 -year clinicopathological study. Int Orthop. 2005;29(6):406-11.
- Needlman RD. Adolescence. In Nelson Textbook of Paediatrics 17th ed. Chapter 14, Berhman R.E, Kliegman R.E, Jenson H.B. (Editors). Philadelphia: WB Saunders Company. 2004;53-8.
- Adler CP, Kozlowski K. Scapular tumors. In: Primary bone tumorous conditions in Children. Springer, London; 1993. DOI:https://doi.org/10.1007/978-1-4471-1951-7_20
- 12. Blacksin MF, Benevenia J. Neoplasms of the scapula. Am J Roentegol. 2000; 6(174):1729-35.
- 13. Perry N, Chauhan A. Radiological casebook. Butterworth & Co Kent England. 1988;6:42.
- Adeniran JJ, Samuel EU, Dike OC, Olayinka SO, Ayokunle O, Nnodu OE, et al. Bone malignancies in orthopaedic hospital Igbobi Lagos, Nigeria. Niger Postgrad Med J. 2014;21(1):66-7.
- Sathiyamoorthy S, Ali SZ. Osteoblastic osteosarcoma: Cytomorphologic characterristics and differential diagnosis on fine needle aspiration. Acta Cytologica. 2012; 56:481-6.
- 16. Njeze N.R, Agu O.D, Uduma FU, Obikili EN. Atypical age presentation in a classical osteosarcoma. Radiotherapy and Oncology International. 2019;1:1-3.

© 2022 Ihuarula and Franklin; This is an Open Access article distributed under the terms of the Creative Commons Attribution License (http://creativecommons.org/licenses/by/4.0), which permits unrestricted use, distribution, and reproduction in any medium, provided the original work is properly cited.

Peer-review history:
The peer review history for this paper can be accessed here:
https://www.sdiarticle5.com/review-history/91422